



Ahmed Al-Juboori^{1*}, Abdalla Mirghani² and Amira Nasser Al Hail³

¹ENT Specialist, department of Surgery, Al Wakra Hospital, Hamad Medical Corporation, Doha, Qatar
²ENT Senior Consultant, Al Wakra Hospital, Hamad Medical Corporation, Qatar
³ENT Senior Consultant, Al Wakra Hospital, Hamad Medical Corporation, Qatar

Dates: Received: 04 March, 2017; **Accepted:** 17 April, 2017; **Published:** 18 April, 2017

***Corresponding author:** Ahmed Al-juboori, Adjunct Assistant Professor, ENT Specialist, department of Surgery, Al Wakra Hospital, Hamad Medical Corporation, Doha, Qatar, Tel: 0097450210987; E-mail: aaljuboori@hamad.qa ; aljubooriahmad@gmail.com ; ahmednas2005@yahoo.com

Keywords: Foreign body throat; Hypopharynx; Glide video laryngoscope

<https://www.peertechz.com>

Case Report

Unusual Route of Impaction, Hypopharyngeal non Penetrating Steel Shrapnel Foreign Body

Abstract

Foreign body injury is one of the most commonly encountered otorhinolaryngologic emergencies. The diagnosis and management of foreign bodies have mainly been based on the type and location of the foreign body. The workplace is a significant contributor to fatal and non-fatal injuries worldwide and an insufficiently appreciated contributor to the total burden of health care costs. Steel workers sustain a higher occupational hazard of penetrating injuries anywhere in the body, including the head and neck. However, we found no reports in the literature about non-penetrating shrapnel foreign body injuries, particularly in the upper aero-digestive tract. This is a case report of a twenty-five years old steelworker who presented to the emergency department in Al Wakra Hospital with a history of non-penetrating steel foreign body impaction in the throat which had been visualized by GlideScope and removed successfully with the assistance of Macintosh laryngoscope without complications. The purpose of this presentation is to highlight the unusual route taken by a shrapnel non-penetrating foreign body, through the open mouth to the hypopharynx. Also, probably this could be the first such case to be reported. A note has, also, been added about its visualization and method of removal, comparing two different techniques.

Introduction

Foreign body ingestion is one of the most commonly encountered otorhinolaryngologic disorders, often requiring urgent decision making and management. In particular, it has been reported that children younger than 3 years exhibit the greatest risk of foreign body swallowing [1,2]. In adults foreign body ingestion occurs commonly, the majority of them pass spontaneously but some of them will impact at the hypopharyngeal level [3]. The result may be severe due to possible ulceration or even perforation with consequent life threatening complications [4,5]. Many studies of foreign body injuries have focused on the case of young patients [2,6]. However it is also important to determine the frequency and characteristics of foreign body injuries in other age groups in addition to young children. Previous studies have demonstrated that some fatal cases occur in elderly patients due to foreign body asphyxia [7].

The diagnosis and management of foreign bodies have mainly been based on the type and location of the foreign body. Therefore, clinical information on the type and location of foreign bodies can expedite the management of these patients [7]. The workplace is a significant contributor to fatal and non-fatal injuries worldwide and an insufficiently appreciated

contributor to the total burden of health care costs, like the occupational hazards of steel workers who manifest with penetrating injuries anywhere in the body [8]. However there are no reported non penetrating injuries of steel worker foreign body injuries particularly in the upper aerodigestive tract.

The aim of the presentation of this case report is to highlight the route of a non-penetrating steel foreign body in the hypopharynx in a steelworker, and probably this could be the first reported case of this unusual route of entry.

Case Report

A twenty-five-years-old steelworker presented to the emergency department in Al Wakra Hospital with a history of foreign body impaction in the throat during work. When one of his colleagues was hammering steel nearby him, he felt something entering through his mouth, when it was open and getting inserted inside the throat. He was complaining of odynophagia, dysphagia with progressive change of voice. On examination, the patient was conscious, afebrile, not in respiratory distress and hemodynamically stable. Complete ear, nose and throat examination was normal, apart from a small wound at the tip of the tongue. Neck examination showed no evidence of external wounds or subcutaneous surgical emphysema but there was mild tenderness over the right side of

the neck. flexible nasolaryngoscopy done under local anesthesia showed impacted foreign body (metal) on the right side of the supraglottic area with edema of the surrounding area of the epiglottis, aryepiglottic fold, arytenoids and part of the vocal fold on the right side. Plain x-ray of the neck, anteroposterior and lateral views, showed evidence of a metallic radio-opaque foreign body at the level of the fourth cervical vertebra directed towards the right side (Figure 1).

The patient was prepared for examination under general anesthesia and the removal of the foreign body with the assistance of rigid scopes. Examination under general anesthesia in the supine position with full sedation and assistance of a GlideScope, revealed a clear video picture of the metallic foreign body in the right pyriform sinus (Figure 2a). Trial of removal through the GlideScope guidance failed, unfortunately, because of difficulties in directing the instrument towards the metallic foreign body. Then with the use of Macintosh laryngoscope the metallic foreign body was removed by forceps measuring 22mm×4mm (Figure 3). Re-examination of the site of the foreign body was done again with the GlideScope and suction to the site of the foreign body to ensure there was no perforation (Figure 2b).

In the postoperative period, the patient was kept for continuous intravenous fluids for the next 24 hours, with frequent checking of the neck for possible emphysema, then fluid diet was started for the next coming hours and then the patient was discharged in good condition on the second postoperative day after psychiatric assessment to make sure that he is of normal mentality.

Discussion

Foreign body ingestion is more common in adults with mental developmental delay, psychiatric and neurological disorders or intoxication and in patients with dentures or dental bridges because of the decrease in tactile sensation during swallowing. The most commonly ingested foreign bodies are fish and chicken bones and there is an apparent predominance of certain types in specific groups of patients [9], e.g. coins and toys in children, razor blades and cutlery in prisoners [10]. Our case report highlights the peculiar route taken by the shrapnel foreign body, through the open oral cavity to the hypopharynx, a route we think have not been reported before. Also, it appears that the foreign body has taken a curved projectile rather than a straight pathway. This is suggested by the fact that no injuries were found in the oral cavity or oropharynx, apart from a small wound at the tip of the tongue. Medline search did not report this kind of foreign body route of entry, so we consider this is the first reported case with such description. GlideScopes represent a recent advancement over the Macintosh laryngoscope. It has increased endotracheal intubation success rate, and it is recommended mainly in the management of potential difficult airways in several patient populations [11]. The use of these devices to remove foreign bodies has been reported previously only in two adult patients affected by a non-impacted partial denture in the hypopharynx [12]. While desirable, it is not reported so far in the pediatric population.

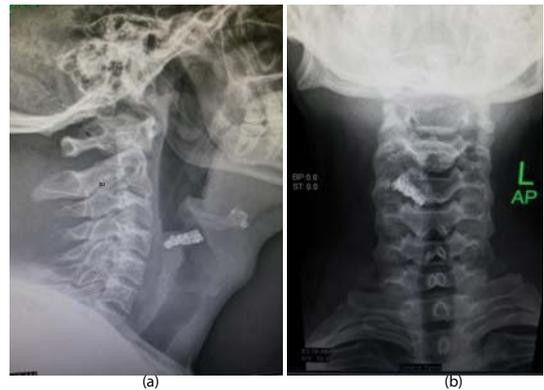

Figure 1: (a) Lateral plain x-ray of the neck shows radio-opaque steel foreign body in the level of 4th cervical vertebra. (b) Anteroposterior view of the same patient.

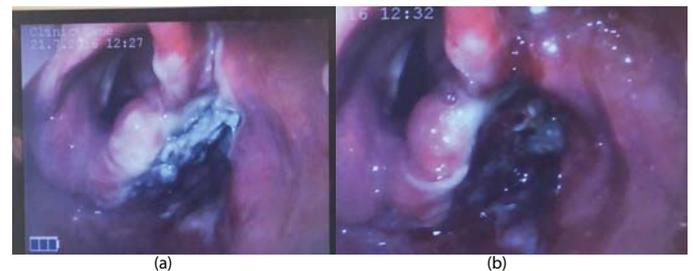

Figure 2: (a) GlideScope video laryngoscope picture shows steel foreign body located in the right pyriform sinus. (b) GlideScope picture after removal.



Figure 3: Steel foreign body.

Je, in a cadaver study, compared Macintosh laryngoscope and the GlideScope for extracting hypopharyngeal foreign bodies. He stated that it is not possible to conclude that videoscopes are inferior to the Macintosh laryngoscope for foreign body extractions, and that the GlideScope might be necessary to aid the foreign body extraction in emergency situations [13]. In our case report, the GlideScope provided good indirect visualization and localization with magnification of the foreign body but it didn't provide good access for removal. On the other hand, the Macintosh provided a direct visualization of the foreign body and easy removal and extraction.

Conclusion

We concluded that this report could be regarded as the first case report of a non-penetrating steel foreign body with an

unusual per oral route of impaction in the hypopharynx. It, also, highlighted its visualization and a comparison between two techniques of its extraction.

References

1. Altkorn R, Chen X, Milkovich S, Stool D, Rider G, et al. (2008) Fatal and non-fatal food injuries among children (aged 0–14 years). *Int J Pediatr Otorhinolaryngol* 72: 1041–1046. [Link: https://goo.gl/8gbeSr](https://goo.gl/8gbeSr)
2. Gregori D1, Salerni L, Scarinzi C, Morra B, Berchiolla P, et al. (2008) Foreign bodies in the upper airways causing complications and requiring hospitalization in children aged 0-14 years: results from the ESFBI study. *Eur Arch Otorhinolaryngol* 265: 971–978. [Link: https://goo.gl/VHdJEu](https://goo.gl/VHdJEu)
3. Chaikhouni A, Kratz JM, Crawford FA (1985) Foreign bodies of the esophagus. *Am Surg* 51: 173-179. [Link: https://goo.gl/C8MCHI](https://goo.gl/C8MCHI)
4. Von Rahden BH, Feih M, Dittler HJ, Stein HJ (2002) Cervical esophagus perforation with sever mediastinitis due to an impacted dental prosthesis. *Dis Esophagus* 15: 340-344. [Link: https://goo.gl/7g048m](https://goo.gl/7g048m)
5. Von Rahden BH, Becker I, Stein HJ (2004) Esophageal perforation by portions of a wild boar. *Zentralbl Chir* 129: 314-346. [Link: https://goo.gl/g7KHTT](https://goo.gl/g7KHTT)
6. Kramer RE, Lerner DG, Lin T, Manfredi M, Shah M, et al. (2015) Management of ingested foreign bodies in children: a clinical report of the NASPGHAN Endoscopy Committee. *J Pediatr Gastroenterol Nutr* 60: 562–574. [Link: https://goo.gl/usug9s](https://goo.gl/usug9s)
7. Kim SY, Park B, Kong IG, Choi HG (2016) Analysis of ingested foreign bodies according to age, type and location: a retrospective observational study. *Clin. Otolaryngol.* 41: 640-645. [Link: https://goo.gl/JAeBDg](https://goo.gl/JAeBDg)
8. Barreto SM, Swerdlow AJ, Schoemaker MJ, Smith PG (2000) Predictors of first nonfatal occupational injury following employment in a Brazilian steelworks. *Scand J Work Environ Health* 26: 523-528. [Link: https://goo.gl/GDK9Tt](https://goo.gl/GDK9Tt)
9. Weissberg D, Refaely Y (2007) Foreign bodies in esophagus. *Ann Thorac Surg* 84: 1854-1857. [Link: https://goo.gl/gRRafX](https://goo.gl/gRRafX)
10. Little DC, Shah SR, St Peter SD, Calkins CM, Morrow SE, et al. (2006) Esophageal foreign bodies in the pediatric population: our first 500 cases. *J Pediatr Surg* 41: 914-918. [Link: https://goo.gl/KEAEQv](https://goo.gl/KEAEQv)
11. Jeffrey Huang J, Chase C (2011) The GlideScope in current clinical practice. *Journal of clinical Anesthesia* 23: 427-432. [Link: https://goo.gl/xAFJPB](https://goo.gl/xAFJPB)
12. Morris LM, Wax MK, Weber SM (2009) Removal of hypopharyngeal foreign bodies with the Glide Scope video laryngoscope. *Otolaryngol Head Neck Surg* 141: 416-417. [Link: https://goo.gl/HfO8Wk](https://goo.gl/HfO8Wk)
13. Je SM, Kim MJ, Chung SP, Chung HS (2012) Comparison of Glide Scope versus Macintosh laryngoscope for the removal of hypopharyngeal foreign body: a randomized cross-over cadaver study. *Resuscitation* 84: 1277-1280. [Link: https://goo.gl/YLX6J7](https://goo.gl/YLX6J7)